



...going one step further



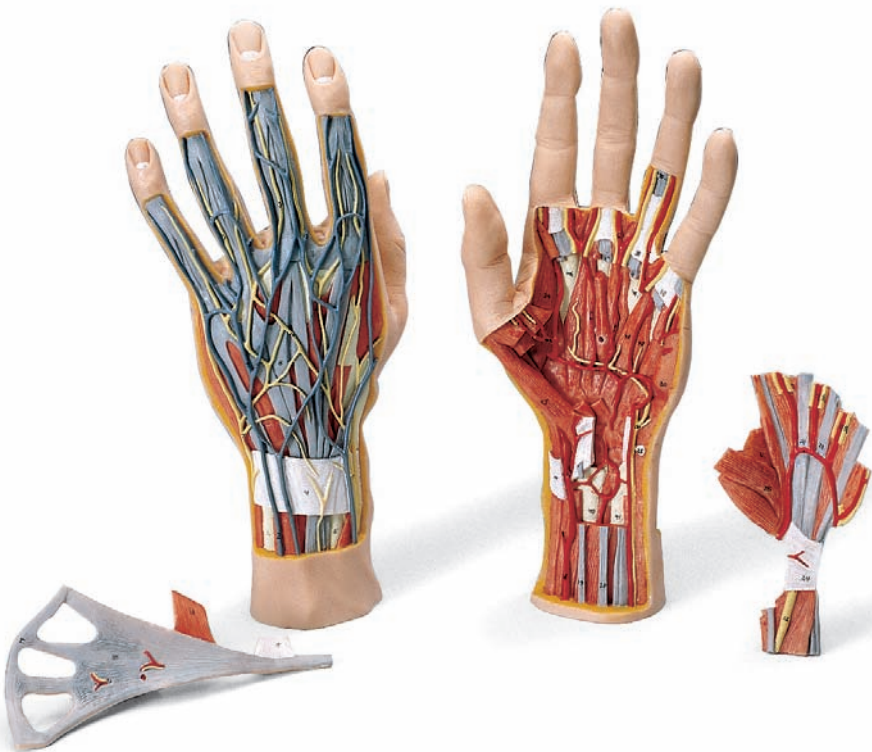

M18

DORSUM MANUS

- 1 Ulna
- 2 V. basilica
- 3 V. cephalica accessoria
- 4 Retinaculum extensorum
- 5 Radius
- 6 Ramus superficialis n. radialis
- 7 Ramus dorsalis n. ulnaris
- 8 M. extensor digitorum, tendo
- 9 Vv. metacarpales dorsales
- 10 Ramus communicans ulnaris
- 11 Aponeurosis dorsalis digiti II-IV
- 12 Vv. intercapitulares
- 13 Nn. digitales dorsales

PALMA

- 14 Lig. carpi palmare
- 15 Aponeurosis palmaris
- 16 M. palmaris brevis
- 17 Lig. metacarpale transversum superficiale
- 18 A. radialis
- 19 M. flexor carpi radialis
- 20 M. palmaris longus
- 21 A. ulnaris
- 22 N. medianus
- 23 Ramus palmaris superficialis a. radialis
- 24 Retinaculum musculorum flexorum
- 25 Os pisiforme
- 26 N. ulnaris
- 27 M. abductor pollicis brevis
- 28 M. flexor pollicis brevis, caput superficiale
- 29 M. flexor digitorum superficialis, tendines
- 30 M. abductor digiti minimi
- 31 M. adductor pollicis, caput transversum
- 32 Arcus palmaris superficialis
- 33 A. ulnaris digiti minimi
- 34 M. interosseus dorsalis I
- 35 Aa. digitales palmares communes
- 36 Nn. digitales palmares communes
- 37 Aa. digitales palmares propriae
- 38 Pars anularis vaginae fibrosae
- 39 Pars cruciformis vaginae fibrosae
- 40 Radius
- 41 Ulna
- 42 Arcus palmaris profundus
- 43 A. princeps pollicis
- 44 Aa. metacarpales palmares
- 45 Ramus profundus n. ulnaris
- 46 Ossa metacarpi
- 47 M. flexor digitorum profundus, tendines
- 48 Mm. interossei palmares

Internal Hand Structure Model, 3-part

English

DORSUM of HAND

- 1 Ulna
- 2 Basilic vein
- 3 Accessory cephalic vein
- 4 Extensor retinaculum
- 5 Radius
- 6 Superficial branch of radial nerve
- 7 Dorsal branch of ulnar nerve
- 8 Extensor digitorum, tendon
- 9 Dorsal metacarpal veins
- 10 Communicating branch of ulnar nerve
- 11 Dorsal digital aponeurosis II-IV
- 12 Intercapitular veins
- 13 Dorsal digital nerves of fingers

PALM

- 14 Palmar carpal ligament
- 15 Palmar aponeurosis
- 16 Palmaris brevis
- 17 Superficial transverse metacarpal ligament
- 18 Radial artery
- 19 Flexor carpi radialis
- 20 Palmaris longus
- 21 Ulnar artery
- 22 Median nerve
- 23 Superficial palmar branch of radial artery
- 24 Flexor retinaculum
- 25 Pisiform
- 26 Ulnar nerve
- 27 Abductor pollicis brevis
- 28 Flexor pollicis brevis, superficial head
- 29 Flexor digitorum superficialis, tendons
- 30 Abductor digiti minimi
- 31 Adductor pollicis, transverse head
- 32 Superficial palmar arch
- 33 Ulnar artery (arteria ulnaris) of the little finger
- 34 Palmar interosseous muscle I
- 35 Common palmar digital arteries
- 36 Common palmar digital nerves
- 37 Proper palmar digital arteries
- 38 Annular ligament
- 39 Cruciform ligament
- 40 Radius
- 41 Ulna
- 42 Deep palmar arch
- 43 Principal pollicis artery
- 44 Palmar metacarpal arteries
- 45 Deep branch of ulnar nerve
- 46 Metacarpals
- 47 Flexor digitorum profundus, tendons
- 48 Palmar interossei