



...going one step further



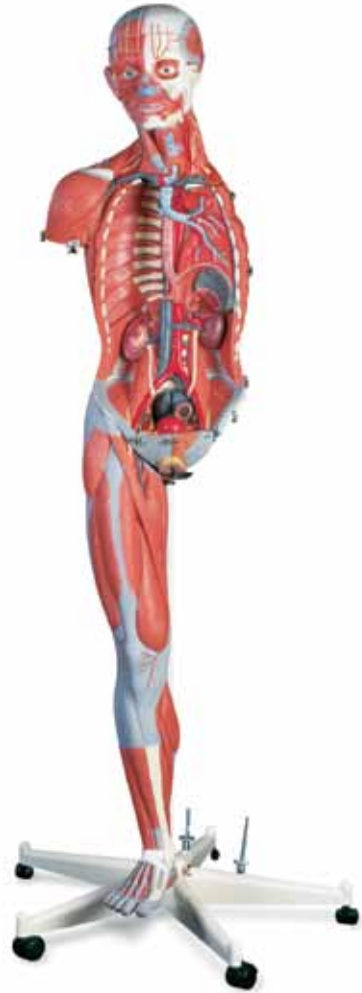

B50

B51

(1000206_1000207)

Latin

Caput

Encephalon

Nn. craniales

- 1 Nn. Olfactorii (I)
- 2 N. opticus (II)
- 3 N. oculomotorius (III)
- 4 N. trochlearis (IV)
- 5 N. trigeminus (V)
- 6 N. abducens (VI)
- 7 N. facialis (VII)
- 8 N. vestibulocochlearis (VIII)
- 9 N. glossopharyngeus (IX)
- 10 N. vagus (X)
- 11 N. accessorius (XI)
- 12 N. hypoglossus (XII)
- 13 Cerebrum**
- 14 Ventriculus lateralis
- 15 Cornu ant. ventriculi lat.
- 16 Ventriculus lateralis, cornu posterius
- 17 Ventriculus lateralis, cornu inferius
- 18 Foramen interventriculare
- 19 Ventriculus lateralis, plexus choroideus
- 20 Nucleus caudatus
- 21 Nucleus caudatus, caput
- 22 Nucleus caudatus, corpus
- 23 Hippocampus
- 24 Hippocampus, pes
- 25 Fimbria hippocampi
- 26 Lobus frontalis
- 27 Lobus parietalis
- 28 Lobus occipitalis
- 29 Lobus temporalis
- 30 Sulcus lateralis
- 31 Corpus callosum
- 32 Corpus callosum, rostrum
- 33 Corpus callosum, genu
- 34 Corpus callosum, truncus
- 35 Corpus callosum, splenium
- 36 Septum pellucidum
- 37 Columna fornicis
- 38 Commissura anterior
- 39 Glandula (Corpus) pineale
- 40 Thalamus
- 41 Adhaesio interthalamica
- 42 Hypothalamus
- 43 Ventriculus tertius
- 44 Plexus choroideus ventriculi tertii
- 45 Commissura epithalamica
- 46 Corpus mamillare
- 47 Recessus infundibuli
- 48 Chiasma opticum
- 49 Cerebellum**
- 50 Cerebellum, corpus medullare

- 51 Vermis cerebelli
- 52 Cerebellum, tonsilla
- 53 Flocculus
- 54 Mesencephalon**
- 55 Aquaeductus mesencephali
- 56 Cerebrum, pedunculus
- 57 Lamina quadrigemina (Lamina tecti)

58 Pons

- 59 Sulcus basilaris
- 60 Ventriculus quartus
- 61 Medulla oblongata**
- 62 Medulla oblongata, pyramis
- 63 Oliva
- 64 Medulla spinalis**
- 65 Canalis centralis
- 66 Medulla spinalis, fissura mediana anterior
- 67 N. cervicalis I
- 68 N. cervicalis II
- 69 Sulcus intermedius posterior
- 70 Fasciculus gracilis (GOLL)
- 71 Sulcus medianus posterior

Cranium internum

- 1 Foveolae granulares
- 2 Sulci arteriae meningae mediae
- 3 Dura mater cranialis
- 4 Sinus sagittalis superior
- 5 Diploe
- Basis cranii**
- 6 Fossa cranii anterior
- 7 Os ethmoidale, lamina cribrosa
- 8 Crista galli
- 9 Canalis opticus
- 10 Processus clinoides anterior
- 11 Hypophysis (Glandula pituitaria)
- 12 Processus clinoides posterior
- 13 Os sphenoidale, ala minor
- 14 Os sphenoidale, ala major
- 15 Fissura orbitalis superior
- 16 Foramen rotundum
- 17 Foramen ovale
- 18 Foramen lacerum
- 19 Fossa cranii media
- 20 Sulcus nervi petrosi minoris
- 21 Eminentia arcuata
- 22 Os temporale, margo superior partis petrosae
- 23 Porus acusticus internus
- 24 Fissura petro-occipitalis
- 25 Sulcus sinus sigmoidei
- 26 Foramen jugulare
- 27 Clivus
- 28 Canalis hypoglossi
- 29 Fossa cranii posterior

- 30 Sulcus sinus transversus
- 31 Os occipitale, protuberantia interna
- 32 Sinus cavernosus
- 33 Plexus basilaris
- 34 Sinus petrosus superior
- 35 Sinus petrosus inferior
- 36 Sinus sigmoideus
- 37 Sinus occipitalis
- 38 Sinus transversus
- 39 Confluens sinuum

Cranium externum

- 40 Os frontale
- 41 Sutura coronalis
- 42 Os parietale
- 43 Sutura sagittalis
- 44 Sutura lambdoidea
- 45 Os occipitale
- 46 Processus mastoideus
- 47 Porus acusticus externus
- 48 Arcus zygomaticus
- 49 Os zygomaticum
- 50 Sutura frontozygomatica
- 51 Foramen supraorbitale
- 52 Saccus lacrimalis
- 53 Os nasale
- 54 Cartilago alaris major
- 55 Sutura zygomaticomaxillaris
- 56 Foramen infraorbitale
- 57 Mandibula, processus condylaris
- 58 Incisura mandibulae
- 59 Mandibula, angulus
- 60 Mandibula, corpus
- 61 Foramen mentale
- 62 Os hyoideum
- 63 Oesophagus, pars cervicalis
- 64 Medulla spinalis

Musculi

- 65 M. epicranius, M. occipitofrontalis, venter frontalis
- 66 M. temporalis
- 67 M. auricularis anterior
- 68 M. epicranius, M. temporoparietalis
- 69 M. auricularis superior
- 70 M. auricularis posterior
- 71 M. epicranius, M. occipitofrontalis, venter occipitalis
- 72 M. orbicularis oculi, pars palpebralis
- 73 M. orbicularis oculi, pars orbitalis
- 74 M. zygomaticus minor
- 75 M. levator labii superioris alaeque nasi
- 76 M. nasalis
- 77 M. orbicularis oris

- 78 M. zygomaticus major
- 79 M. buccinator
- 80 M. masseter
- 81 M. risorius
- 82 M. depressor anguli oris
- 83 M. depressor labii inferioris
- 84 M. mentalis
- 85 M. hyoglossus
- 86 M. geniohyoideus
- 87 M. mylohyoideus
- 88 M. digastricus, venter anterior
- 89 M. digastricus, venter posterior
- 90 M. stylohyoideus
- 91 M. omohyoideus, venter superior
- 92 M. omohyoideus, venter inferior
- 93 M. sternohyoideus
- 94 M. sternothyroideus
- 95 M. thyrohyoideus
- 96 M. cricothyroideus
- 97 M. sternocleidomastoideus
- 98 M. scalenus anterior
- 99 M. scalenus medius
- 100 M. scalenus posterior
- 101 M. levator scapulae
- 102 M. splenius capitis
- 103 M. rhomboideus minor
- 104 M. trapezius, pars descendens
- 105 M. trapezius, pars transversa
- 106 M. erector spinae

Vasa

- 107 A. carotis communis
- 108 A. carotis externa
- 109 A. thyroidea superior
- 110 A. laryngea superior
- 111 A. lingualis
- 112 A. facialis
- 113 A. angularis
- 114 A. occipitalis
- 115 A. auricularis posterior
- 116 A. temporalis superficialis
- 117 A. zygomaticoorbitalis
- 118 A. maxillaris
- 119 A. carotis interna
- 120 A. supratrochlearis
- 121 A. subclavia 3rd portion
- 122 Truncus thyrocervicalis
- 123 A. thyroidea inferior
- 124 A. thoracica interna
- 125 A. et V. intercostalis posterior I
- 126 V. jugularis interna
- 127 V. jugularis externa
- 128 V. subclavia

Latin

Nervi

- 129 N. supraorbitalis (V1)
- 130 N. supratrochlearis (V1)
- 131 R. zygomaticofacialis n. zygomatici (V2)
- 132 N. infraorbitalis (V2)
- 133 N. mentalis (V3)
- 134 N. auriculotemporalis (V3)
- 135 Plexus parotideus (VII)
- 136 N. occipitalis major
- 137 N. occipitalis minor, Plexus cervicalis
- 138 N. auricularis magnus, Plexus cervicalis
- 139 N. transversus colli, Plexus cervicalis
- 140 N. phrenicus, Plexus cervicalis
- 141 Nn. cervicales, rami ventrales
- 142 Plexus brachialis

Glandulae

- 143 Glandula lacrimalis
- 144 Glandula parotidea
- 145 Ductus parotideus
- 146 Glandula submandibularis
- 147 Glandula thyroidea
- 148 Cartilago thyroidea
- 149 Membrana thyrohyoidea
- 150 Lig. cricothyroideum

151 Cartilagine tracheales

Extremitas Superior

- 1 Clavicula
- 2 Acromion
- 3 Scapula, spina
- 4 Humerus

Musculi

- 5 M. subscapularis
- 6 M. supraspinatus
- 7 M. infraspinatus
- 8 M. teres minor
- 9 M. teres major
- 10 M. deltoideus
- 11 M. biceps brachii
- 12 M. biceps brachii, caput longum
- 13 M. biceps brachii, caput breve
- 14 M. brachialis
- 15 M. coracobrachialis
- 16 M. triceps brachii, caput laterale
- 17 M. triceps brachii, caput longum
- 18 M. triceps brachii, caput mediale
- 19 M. brachioradialis
- 20 M. extensor carpi radialis longus
- 21 M. extensor carpi radialis brevis
- 22 M. pronator teres
- 23 M. flexor carpi radialis
- 24 M. palmaris longus
- 25 M. flexor carpi ulnaris

- 26 M. flexor digitorum superficialis manus
- 27 M. flexor digitorum profundus manus
- 28 M. flexor pollicis longus
- 29 M. pronator quadratus
- 30 M. extensor digitorum manus
- 31 M. extensor digiti minimi
- 32 M. extensor carpi ulnaris
- 33 M. anconeus
- 34 M. supinator
- 35 M. abductor pollicis longus
- 36 M. extensor pollicis longus
- 37 M. extensor indicis
- 38 Retinaculum extensorum
- 39 Mm. interossei dorsales manus
- 40 M. opponens pollicis
- 41 M. abductor pollicis brevis
- 42 M. flexor pollicis brevis
- 43 M. adductor pollicis
- 44 Mm. lumbricales manus
- 45 M. abductor digiti minimi manus
- 46 Retinaculum flexorum
- 47 M. palmaris longus, tendo
- 48 M. flexor digitorum superficialis, tendo
- 49 M. flexor pollicis longus, tendo
- 50 M. extensor pollicis longus, tendo
- 51 Connexus intertendinei
- 52 M. extensor digitorum manus, tendo
- 53 M. triceps brachii, tendo

Vasa

- 54 A. axillaris
- 55 A. circumflexa humeri anterior
- 56 A. brachialis
- 57 A. collateralis ulnaris superior
- 58 A. radialis
- 59 A. ulnaris
- 60 A. interossea posterior
- 61 A. interossea anterior
- 62 A. radialis, ramus palmaris superficialis
- 63 Arcus palmaris superficialis
- 64 Aa. digitales palmares communes
- 65 Aa. digitales palmares propriae
- 66 Aa. metacarpales dorsales
- 67 A. ulnaris ramus carpalis dorsalis

Nervi

- 68 N. thoracodorsalis
- 69 N. ulnaris
- 70 N. medianus
- 71 N. musculocutaneus
- 72 N. axillaris
- 73 N. radialis
- 74 N. radialis, ramus profundus
- 75 N. interosseus anterior
- 76 N. ulnaris, nn. digitales palmares proprii

77 N. radialis, ramus superficialis

Extremitas Inferior

- 1 Femur, caput
- 2 Trochanter major
- 3 Patella
- 4 Tibia
- 5 Fibula
- 6 Malleolus medialis
- 7 Malleolus lateralis
- 8 Os metatarsale I
- 9 Calcaneus
- 10 Tendo calcanei
- Musculi**
- 11 M. gluteus maximus
- 12 M. gluteus medius
- 13 M. piriformis
- 14 M. gemellus superior
- 15 M. obturatorius internus
- 16 M. gemellus inferior
- 17 M. quadratus femoris
- 18 M. tensor fasciae latae
- 19 Tractus iliotibialis
- 20 M. rectus femoris
- 21 M. vastus lateralis
- 22 M. vastus intermedius
- 23 M. vastus medialis
- 24 M. sartorius
- 25 M. iliopsoas
- 26 M. adductor longus
- 27 M. gracilis
- 28 M. adductor magnus
- 29 M. semimembranosus
- 30 M. semitendinosus
- 31 M. biceps femoris, caput longum
- 32 M. biceps femoris, caput breve
- 33 M. tibialis anterior
- 34 M. extensor digitorum longus pedis
- 35 M. fibularis (peroneus) longus
- 36 M. fibularis (peroneus) brevis
- 37 M. gastrocnemius, caput laterale
- 38 M. gastrocnemius, caput mediale
- 39 M. soleus
- 40 M. tibialis posterior
- 41 M. popliteus
- 42 M. flexor digitorum longus pedis
- 43 M. flexor hallucis longus
- 44 M. extensor hallucis longus
- 45 M. extensor hallucis brevis
- 46 M. extensor digitorum brevis pedis
- 47 M. abductor digiti minimi pedis
- 48 M. flexor digiti minimi brevis pedis
- 49 M. flexor digitorum brevis pedis

- 50 M. lumbricalis pedis
- 51 M. flexor hallucis brevis
- 52 M. abductor hallucis
- 53 Mm. interossei dorsales pedis
- 54 M. rectus femoris, tendo
- 55 M. sartorius, tendo
- 56 Retinaculum musculorum extensorum inferius
- 57 Retinaculum musculorum fibularium (peroneorum) superius
- 58 Retinaculum musculorum fibularium (peroneorum) inferius
- 59 M. extensor hallucis longus, tendo
- 60 M. extensor digitorum longus pedis, tendines
- 61 M. fibularis (peroneus) brevis, tendo
- 62 M. fibularis (peroneus) longus, tendo
- 63 Aponeurosis plantaris
- Vasa**
- 64 A. glutealis superior
- 65 A. glutealis inferior
- 66 A. circumflexa femoris medialis
- 67 A. femoralis
- 68 V. femoralis
- 69 A. circumflexa femoris lateralis, ramus ascendens
- 70 A. circumflexa femoris lateralis, ramus descendens
- 71 . profunda femoris
- 72 A. poplitea
- 73 V. poplitea
- 74 A. superior medialis genus
- 75 A. superior lateralis genus
- 76 A. inferior medialis genus
- 77 A. inferior lateralis genus
- 78 A. tibialis posterior
- 79 V. tibialis posterior
- 80 A. tibialis anterior
- 81 A. fibularis
- 82 A. malleolaris anterior lateralis
- Nervi**
- 83 N. ischiadicus
- 84 N. femoralis
- 85 N. tibialis
- 86 N. fibularis communis
- 87 N. fibularis profundus
- 88 N. fibularis superficialis

Torso

Thorax

- 1 Sternum
- 2 Sternum, processus xiphoideus
- 3 Sternum, manubrium
- 4 Incisura jugularis
- 5 Lig. sternoclaviculare anterius
- 6 Costa 1-12

Latin

Musculi

- 7 M. infraspinatus
- 8 M. teres minor
- 9 M. teres major
- 10 M. latissimus dorsi
- 11 Fascia thoracolumbalis
- 12 M. serratus posterior inferior
- 13 M. longissimus thoracis
- 14 M. rhomboideus major
- 15 M. serratus posterior superior
- 16 M. trapezius, pars ascendens
- 17 M. serratus anterior
- 18 M. pectoralis minor
- 19 M. subclavius
- 20 Mm. intercostales externi
- 21 Mm. intercostales interni
- 22 M. pectoralis major, pars abdominalis
- 23 M. pectoralis major, pars sternocostalis
- 24 M. pectoralis major, pars clavicularis
- 25 M. sternocleidomastoideus, Origo
- 26 M. sternohyoideus, Origo
- 27 M. sternothyroideus, Origo
- 28 M. scalenus ant., Insertio
- 29 M. transversus thoracis

Diaphragma

- 30 Diaphragma, pars sternalis
- 31 Diaphragma, pars costalis
- 32 Hiatus oesophageus
- 33 Diaphragma, centrum tendineum
- 34 Foramen v. cavae
- 35 Hiatus aorticus
- 36 Oesophagus, Pars thoracica

Cor

- 37 Atrium dextrum
- 38 Auricula dextra
- 39 Ventriculus dexter
- 40 Atrium sinistrum
- 41 Auricula sinistra
- 42 Ventriculus sinister
- 43 Apex cordis
- 44 Septum interventriculare
- 45 Valva atrioventricularis dextra (Valva tricuspidalis)
- 46 Valva trunci pulmonalis
- 47 Valva atrioventricularis sinistra (Valva mitralis)
- 48 Valva aortae
- 49 Mm. papillares
- 50 A. coronaria dextra
- 51 A. coronaria dextra, ramus interventricularis posterior
- 52 A. coronaria sinistra
- 53 A. coronaria sinistra, ramus interventricularis anterior

- 54 A. coronaria sinistra, ramus circumflexus
 - 55 Sinus coronarius
 - 56 V. cardiaca magna (coronaria sinistra)
 - 57 V. cardiaca media (interventricularis posterior)
 - 58 V. cardiaca parva (coronaria dextra)
 - 59 Truncus pulmonalis
 - 60 A. pulmonalis dextra
 - 61 A. pulmonalis sinistra
 - 62 Aorta, pars ascendens
 - 63 Aorta, arcus
 - 64 Truncus brachiocephalicus
 - 65 A. carotis communis, Origo
 - 66 A. subclavia sinistra, 1st portion
 - 67 Aorta, pars thoracica
 - 68 A. intercostalis
 - 69 N. intercostalis
 - 70 V. intercostalis posterior
 - 71 V. azygos
 - 72 V. brachiocephalica dextra
 - 73 V. brachiocephalica sinistra
 - 74 V. cava superior
 - 75 V. cava inferior
 - 76 Vv. pulmonales dextrae
 - 77 Vv. pulmonales sinistrae
- ### 78 Thymus
- 79 Rr. Thymici
- ### Pulmo
- 80 Pulmo, apex
 - 81 Pulmo dexter, lobus superior
 - 82 Fissura horizontalis
 - 83 Pulmo dexter, lobus medius
 - 84 Fissura obliqua
 - 85 Pulmo dexter, lobus inferior
 - 86 Pulmo, facies diaphragmatica
 - 87 Lig. pulmonale
 - 88 Pulmo, hilum
 - 89 Pulmo, impressio cardiaca
 - 90 Pulmo sinister, incisura cardiaca
 - 91 Pulmo sinister, lobus superior
 - 92 Lingula pulmonis sinistri
 - 93 Pulmo sinister, lobus inferior
 - 94 Pleura parietalis
 - 95 Trachea
 - 96 Trachea, bifurcatio
 - 97 Bronchus principalis dexter
 - 98 Bronchus principalis sinister
 - 99 Bronchus lobaris superior sinister
 - 100 Bronchus lobaris inferior sinister
 - 101 Bronchus lobaris superior dexter
 - 102 Bronchus lobaris medius dexter
 - 103 Bronchus lobaris inferior dexter
- ### 104 Mamma, lobuli glandulae
- 105 Papilla mammaria

Abdomen

106 Anulus umbilicalis

Musculi

107 M. obliquus internus abdominis

108 M. obliquus externus abdominis

109 Vagina m. recti abdominis, lamina anterior

110 Linea alba

111 M. rectus abdominis

112 Intersectio tendinea

113 Vagina m. recti abdominis, lamina posterior

114 Linea arcuata

115 M. transversus abdominis

116 M. quadratus lumborum

117 M. psoas major

118 M. iliacus

119 M. levator ani

120 M. transversus perinei profundus

121 M. piriformis

Vasa

122 Aorta, pars abdominalis

123 Truncus coeliacus

124 Aa. testiculares (ovaricae)

125 A. mesenterica inferior

126 Aorta, bifurcatio

127 A. iliaca communis

128 A. iliaca interna

129 A. iliaca externa

130 V. iliaca externa

131 V. iliaca interna

132 V. iliaca communis

133 Oesophagus, pars abdominalis**Gaster**

134 Cardia

135 Gaster, fundus

136 Gaster, corpus

137 Pars pylorica

138 Pylorus

139 Gaster, curvatura major

140 Gaster, curvatura minor

141 Gaster, incisura cardialis

142 Gaster, incisura angularis

143 Plicae gastricae

144 A. gastrica dextra

145 A. gastrica sinistra

146 A. gastromentalis dextra

147 A. gastromentalis sinistra

148 Omentum majus

Hepar

149 Hepar, lobus dexter

150 Hepar, lobus sinister

151 Hepar, lobus caudatus

152 Hepar, lobus quadratus

153 Hepar, impressio colica

154 Hepar, impressio duodenalis

155 Hepar, impressio renalis

156 Hepar, impressio gastrica

157 Lig. teres hepatis

158 Lig. falciforme hepatis

159 Vv. hepaticae

160 V. portae hepatis

161 A. hepatica propria

162 Ductus hepaticus communis

163 Ductus cysticus

164 Vesica biliaris

165 Ductus choledochus

Pancreas

166 Pancreas, cauda

167 Pancreas, corpus

168 Pancreas, caput

169 Ductus pancreaticus

170 Ductus pancreaticus accessorius (SANTORINI)

Duodenum

171 Duodenum, ampulla

172 Duodenum, pars descendens

173 Duodenum, pars horizontalis (pars inferior)

174 Duodenum, pars ascendens

175 Flexura duodenojejunalis

176 Flexura duodeni sup.

177 Duodenum, plicae cirulares

178 Duodenum, papilla minor

179 Duodenum, papilla major (VATER)

180 A. gastroduodenalis

181 A. mesenterica superior

182 A. pancreaticoduodenalis inferior

183 Aa. jejunales et ileales

184 V. mesenterica superior

185 V. colica dextra

Splen (Lien)

186 Splen (Lien), hilum

187 A. splenica (A. lienalis)

188 V. splenica (V. lienalis)

189 Jejunum**190 Ileum**

191 Valva ileocecalis (Valva ilealis)

Colon

192 Cecum

193 Appendix vermiformis

194 Colon ascendens

195 Colon transversum

196 Colon descendens

197 Colon sigmoideum

198 Taenia libera

199 Mesenterium

200 A. ileocolica

201 A. colica dextra

202 A. colica sinistra

Latin

- 203 Aa. sigmoideae
Ren
204 Ren dexter
205 Ren, cortex
206 Ren, medulla, pyramides renales
207 Ren, papilla
208 Ren, calix major
209 Ren, pelvis
210 Ureter dexter
211 V. renalis dextra
212 A. renalis sinistra
Glandula suprarenalis
213 Glandula suprarenalis dextra
214 A. suprarenalis inferior
215 V. suprarenalis
- Ossa Pelvis**
216 Promontorium
217 Os coccygis
218 Os ischii, ramus
219 Os pubis, ramus inferior
220 Tuberculum pubicum
221 Corpus ossis pubis
222 Incisura acetabuli
223 Fossa acetabuli
224 Facies lunata
225 Os ilium, Corpus
226 Spina iliaca anterior superior
227 Os ilium, ala
228 Crista iliaca
229 Spina iliaca posterior superior
230 Incisura ischiadica major
- Organa genitalia masculina**
231 Penis
232 Penis, preputium
233 Penis, glans
234 Penis, corpus cavernosum
235 Penis, corpus spongiosum
236 Fascia penis profunda
237 Scrotum
238 Testis
239 Epididymis, caput
240 Epididymis, corpus
241 Epididymis, cauda
242 Plexus pampiniformis
243 Funiculus spermaticus
244 M. cremaster
245 Fascia spermatica externa
246 Canalis inguinalis
247 Anulus inguinalis superficialis, Crus laterale
248 Anulus inguinalis superficialis, Crus mediale
249 M. pyramidalis
- 250 Peritoneum parietale
251 Ductus deferens
252 Vesica urinaria
253 Prostata
254 Ureter sinister
255 Vesicula seminalis
256 Rectum
257 M. sphincter ani externus
258 M. sphincter ani internus
259 Rectum, plica transversa
260 Urethra masculina, pars prostatica
261 Urethra
262 Symphysis pubica (discus interpubicus)
- Organa genitalia feminina**
263 A. ovarica sinistra
264 Ovarium, lig. proprium
265 Tuba uterina (Salpinx)
266 Uterus, lig. teres
267 Ovarium
268 Uterus, lig. latum
269 Uterus
270 Cervix uteri
271 Tuba uterina, ostium
272 Vagina
273 Labium majus pudendi
274 Labium minus pudendi
275 Clitoris
276 Lig. umbilicale mediale

Muscle Figure

English

Head

Encephalon

Cranial nerves

- 1 Olfactory nerves (I)
- 2 Optic nerves (II)
- 3 Oculomotor nerve (III)
- 4 Trochlear nerve (IV)
- 5 Trigeminal nerve (V)
- 6 Abducent nerve (VI)
- 7 Facial nerve (VII)
- 8 Vestibulocochlear nerve (VIII)
- 9 Glossopharyngeal nerve (IX)
- 10 Vagus nerve (X)
- 11 Accessory nerve (XI)
- 12 Hypoglossal nerve (XII)

Cerebrum

- 14 Lateral ventricle
- 15 Anterior horn of lateral ventricle
- 16 Posterior horn of lateral ventricle
- 17 Inferior horn of lateral ventricle
- 18 Interventricular foramen
- 19 Choroid plexus of lateral ventricle
- 20 Caudate nucleus
- 21 Head of caudate nucleus
- 22 Body of caudate nucleus
- 23 Hippocampus
- 24 Foot of hippocampus
- 25 Fimbria of hippocampus
- 26 Frontal lobe
- 27 Parietal lobe
- 28 Occipital lobe
- 29 Temporal lobe
- 30 Lateral sulcus
- 31 Corpus callosum
- 32 Rostrum of corpus callosum
- 33 Genu of corpus callosum
- 34 Trunk of corpus callosum
- 35 Splenium of corpus callosum
- 36 Pellucid septum
- 37 Column of fornix
- 38 Anterior commissure
- 39 Pineal body
- 40 Thalamus
- 41 Interthalamic connexus
- 42 Hypothalamus
- 43 Third ventricle
- 44 Choroid plexus of third ventricle
- 45 Posterior commissure
- 46 Mamillary body
- 47 Infundibular recess
- 48 Optic chiasm
- 49 Cerebellum**
- 50 Medullary body of cerebellum

51 Vermis of cerebellum

52 Cerebellar tonsil

53 Floccule

54 Mesencephalon

55 Aqueduct of mesencephalon

56 Peduncle of cerebrum

57 Lamina quadrigemina

58 Pons (bridge of Varolius)

59 Basilar sulcus

60 Fourth ventricle

61 Medulla oblongata

62 Pyramid of medulla oblongata

63 Olive (olivary body)

64 Spinal marrow

65 Central canal

66 Anterior median fissure of spinal marrow

67 Cervical nerve I

68 Cervical nerve II

69 Posterior intermediate sulcus

70 Fasciculus gracilis of spinal cord

71 Posterior median sulcus

Internal skull

1 Granular foveolae

2 Grooves for middle meningeal artery

3 Dura mater of brain

4 Superior sagittal sinus

5 Diploe

Cranial base

6 Anterior cranial fossa

7 Cribrous lamina of ethmoid bone

8 Cock's comb

9 Optic canal (optic foramen)

10 Anterior clinoid process

11 Pituitary gland (hypophysis)

12 Posterior clinoid process

13 Small wing of sphenoid bone

14 Great wing of sphenoid bone

15 Superior orbital fissure

16 Round foramen

17 Oval foramen

18 Foramen lacerum

19 Medial cranial fossa

20 Sulcus of lesser petrosal nerve

21 Arcuate eminence

22 Superior border of petrous part of temporal bone

23 Internal acoustic pore

24 Petrooccipital fissure

25 Sulcus of sigmoid sinus

26 Jugular foramen

27 Clivus

28 Hypoglossal canal

- 29 Posterior cranial fossa
- 30 Sulcus transverse sinus
- 31 Internal occipital protuberance
- 32 Cavernous sinus
- 33 Basilar plexus
- 34 Superior petrosal sinus
- 35 Inferior petrosal sinus
- 36 Sigmoid sinus
- 37 Occipital sinus
- 38 Transverse sinus
- 39 Confluence of sinuses

External skull

- 40 Frontal bone
- 41 Coronal suture
- 42 Parietal bone
- 43 Sagittal suture
- 44 Lambdoid suture
- 45 Occipital bone
- 46 Mastoid process
- 47 External acoustic pore
- 48 Zygomatic arch
- 49 Zygomatic bone (cheekbone)
- 50 Frontozygomatic suture
- 51 Supraorbital foramen
- 52 Lacrimal sac
- 53 Nasal bone
- 54 Major alar cartilage
- 55 Zygomaticomaxillary suture
- 56 Infraorbital foramen
- 57 Condyle of mandible
- 58 Mandibular notch
- 59 Mandibular angle (angle of jaw)
- 60 Mandibular body
- 61 Mental foramen
- 62 Hyoid bone
- 63 Cervical part of Esophagus (gullet)
- 64 Spinal marrow

Muscles

- 65 Epicranial muscle, Frontal belly of occipitofrontalis muscle
- 66 Temporalis muscle
- 67 Auricularis anterior muscle
- 68 Epicranial muscle, Temporoparietalis muscle
- 69 Auricularis superior muscle
- 70 Auricularis posterior muscle
- 71 Epicranial muscle, Occipital belly of occipitofrontal muscle
- 72 Palpebral part of orbicularis oculi muscle
- 73 Orbital part of orbicularis oculi muscle
- 74 Zygomaticus minor muscle
- 75 Levator labii superioris alaeque nasi muscle
- 76 Nasal muscle

- 77 Orbicularis oris muscle
- 78 Zygomaticus major muscle
- 79 Buccinator muscle
- 80 Masseter muscle
- 81 Risorius muscle
- 82 Depressor anguli oris muscle
- 83 Depressor labii inferioris muscle
- 84 Mental muscle
- 85 Hyoglossus muscle
- 86 Genohyoideus muscle
- 87 Mylohyoideus muscle
- 88 Anterior belly of digastric muscle
- 89 Posterior belly of digastric muscle
- 90 Stylohyoideus muscle
- 91 Superior belly of omohyoid muscle
- 92 Inferior belly of omohyoid muscle
- 93 Sternohyoideus muscle
- 94 Sternothyroideus muscle
- 95 Thyrohyoideus muscle
- 96 Cricothyroid muscle
- 97 Sternocleidomastoideus muscle
- 98 Scalenus anterior muscle
- 99 Scalenus medius muscle
- 100 Scalenus posterior muscle
- 101 Levator scapulae muscle
- 102 Splenius capitis muscle
- 103 Rhomboideus minor muscle
- 104 Trapezius muscle, descending part
- 105 Trapezius muscle, transverse part
- 106 Erector spinae muscle

Vessels

- 107 Common carotid artery
- 108 External carotid artery
- 109 Superior thyroid artery
- 110 Superior laryngeal artery
- 111 Lingual artery
- 112 Facial artery
- 113 Angular artery
- 114 Occipital artery
- 115 Posterior auricular artery
- 116 Superficial temporal artery
- 117 Zygomaticoorbital artery
- 118 Maxillary artery
- 119 Internal carotid artery
- 120 Supratrochlear artery
- 121 Subclavian artery, 3rd portion
- 122 Thyrocervical trunk
- 123 Inferior thyroid artery
- 124 Internal thoracic artery
- 125 Posterior intercostal artery and vein I
- 126 Internal jugular vein
- 127 External jugular vein
- 128 Subclavian vein

Muscle Figure

English

Nerves

- 129 Supraorbital nerve
- 130 Supratrochlear nerve
- 131 Zygomaticofacial branch of zygomatic nerve
- 132 Infraorbital nerve
- 133 Mental nerve
- 134 Auriculotemporal nerve
- 135 Parotid plexus (VII)
- 136 Greater occipital nerve
- 137 Lesser occipital nerve, Cervical plexus
- 138 Great auricular nerve, Cervical plexus
- 139 Transverse cervical nerve, Cervical plexus
- 140 Phrenic nerve, Cervical plexus
- 141 Ventral branches of cervical nerves
- 142 Brachial plexus

Glands

- 143 Lacrimal gland
- 144 Parotid gland
- 145 Parotid duct (duct of STENON)
- 146 Submandibular gland
- 147 Thyroid gland
- 148 Thyroid cartilage
- 149 Thyroid membrane
- 150 Cricothyroid ligament
- 151 **Tracheal cartilages**

Superior extremity

- 1 Clavicle
 - 2 Acromion (acromial bone)
 - 3 Scapular spine
 - 4 Humerus
- ### Muscles
- 5 Subscapularis muscle
 - 6 Supraspinatus muscle
 - 7 Infraspinatus muscle
 - 8 Teres minor muscle
 - 9 Teres major muscle
 - 10 Deltoides muscle
 - 11 Biceps brachii muscle
 - 12 Long head of biceps brachii muscle
 - 13 Short (medial) head of biceps brachii muscle
 - 14 Brachialis muscle
 - 15 Coracobrachialis muscle
 - 16 Lateral head of triceps brachii muscle
 - 17 Long head of triceps brachii muscle
 - 18 Medial head of triceps brachii muscle
 - 19 Brachioradialis muscle
 - 20 Extensor carpi radialis longus muscle
 - 21 Extensor carpi radialis brevis muscle
 - 22 Pronator teres muscle
 - 23 Flexor carpi radialis muscle
 - 24 Palmaris longus muscle
 - 25 Flexor carpi ulnaris muscle

- 26 Flexor digitorum superficialis muscle
- 27 Flexor digitorum profundus muscle
- 28 Flexor pollicis longus muscle
- 29 Pronator quadratus muscle
- 30 Extensor digitorum muscle of hand
- 31 Extensor digiti minimi muscle
- 32 Extensor carpi ulnaris muscle
- 33 Anconeus muscle
- 34 Supinator muscle
- 35 Abductor pollicis longus muscle
- 36 Extensor pollicis longus muscle
- 37 Extensor indicis muscle
- 38 Extensor retinaculum
- 39 Dorsal interosseous muscles of hand
- 40 Opponens pollicis muscle
- 41 Abductor pollicis brevis muscle
- 42 Flexor pollicis brevis muscle
- 43 Adductor pollicis muscle
- 44 Lumbrical muscles of hand
- 45 Abductor digiti minimi muscle of hand
- 46 Flexor retinaculum
- 47 Tendon of palmaris longus muscle
- 48 Tendon of flexor digitorum superficialis muscle
- 49 Tendon of flexor pollicis longus muscle
- 50 Tendon of extensor pollicis longus muscle
- 51 Tendinous junction
- 52 Tendon of extensor digitorum muscle of hand
- 53 Tendon of triceps brachii muscle

Vessels

- 54 Axillary artery
- 55 Anterior circumflex humeral artery
- 56 Brachial artery
- 57 Superior collateral ulnar artery
- 58 Radial artery
- 59 Ulnar artery
- 60 Posterior interosseous artery
- 61 Anterior interosseous artery
- 62 Superficial palmar branch of radial artery
- 63 Superficial palmar arch
- 64 Common palmar digital arteries
- 65 Proper palmar digital arteries
- 66 Dorsal metacarpal arteries
- 67 Dorsal carpal branch of ulnar artery

Nerves

- 68 Thoracodorsal nerve
- 69 Ulnar nerve
- 70 Median nerve
- 71 Musculocutaneous nerve
- 72 Axillary nerve
- 73 Radial nerve
- 74 Deep branch of radial nerve
- 75 Anterior interosseous nerve of forearm

- 76 Proper palmar digital nerves of ulnar nerve
- 77 Superficial branch of radial nerve

Inferior extremity

- 1 Head of femur (femoral head)
- 2 Greater trochanter
- 3 Patella
- 4 Tibia (shin bone)
- 5 Fibula
- 6 Medial malleolus
- 7 Lateral malleolus
- 8 Metatarsal bone I
- 9 Calcaneus (heel bone)
- 10 Heel tendon
- Muscles**
- 11 Gluteus maximus muscle
- 12 Gluteus medius muscle
- 13 Piriformis muscle
- 14 Gemellus superior muscle
- 15 Obturator internus muscle
- 16 Gemellus inferior muscle
- 17 Quadratus femoris muscle
- 18 Tensor fasciae latae muscle
- 19 Iliotibial tract
- 20 Rectus femoris muscle
- 21 Vastus lateralis muscle
- 22 Vastus intermedius muscle
- 23 Vastus medialis muscle
- 24 Sartorius muscle
- 25 Iliopsoas muscle
- 26 Adductor longus muscle
- 27 Gracilis muscle
- 28 Adductor magnus muscle
- 29 Semimembranosus muscle
- 30 Semitendinosus muscle
- 31 Long head of biceps femoris muscle
- 32 Short head of biceps femoris muscle
- 33 Tibialis anterior muscle
- 34 Extensor digitorum longus muscle (of foot)
- 35 Peroneus longus muscle
- 36 Peroneus brevis muscle
- 37 Lateral (great) head of gastrocnemius muscle
- 38 Medial head of gastrocnemius muscle
- 39 Soleus muscle
- 40 Tibialis posterior muscle
- 41 Popliteus muscle
- 42 Flexor digitorum longus muscle
- 43 Flexor hallucis longus muscle
- 44 Extensor hallucis longus muscle
- 45 Extensor hallucis brevis muscle
- 46 Extensor digitorum brevis muscle of foot
- 47 Abductor digiti minimi muscle of foot
- 48 Flexor digiti minimi brevis muscle of foot

- 49 Flexor digitorum brevis muscle
- 50 Lumbrical muscle of foot
- 51 Flexor hallucis brevis muscle
- 52 Abductor hallucis muscle
- 53 Dorsal interosseous muscles of foot
- 54 Tendon of rectus femoris muscle
- 55 Tendon of sartorius muscle
- 56 Cruciate ligament of ankle
- 57 Superior peroneal retinaculum
- 58 Inferior peroneal retinaculum
- 59 Tendon of extensor hallucis longus muscle
- 60 Tendons of extensor digitorum longus pedis muscle
- 61 Tendon of peroneus brevis muscle
- 62 Tendon of peroneus longus muscle
- 63 Plantar aponeurosis
- Vessels**
- 64 Superior gluteal artery
- 65 Inferior gluteal artery
- 66 Medial circumflex femoral artery
- 67 Femoral artery
- 68 Femoral vein
- 69 Ascending branch of medial circumflex femoral artery
- 70 Descending branch of lateral circumflex femoral artery
- 71 Deep femoral artery
- 72 Popliteal artery
- 73 Popliteal vein
- 74 Medial superior artery of knee
- 75 Lateral superior artery of knee
- 76 Medial inferior artery of knee
- 77 Lateral inferior artery of knee
- 78 Posterior tibial artery
- 79 Posterior tibial vein
- 80 Anterior tibial artery
- 81 Fibular artery (peroneal artery)
- 82 Lateral anterior malleolar artery
- Nerves**
- 83 Sciatic nerve
- 84 Femoral nerve
- 85 Tibial nerve
- 86 Common fibular nerve
- 87 Deep peroneal nerve
- 88 Superficial fibular nerve

Torso**Thorax**

- 1 Breast bone
- 2 Xiphoid process
- 3 Manubrium of sternum
- 4 Jugular notch
- 5 Anterior sternoclavicular ligament

Muscle Figure

English

- 6 Rib 1-12
- Muscles**
- 7 Infraspinatus muscle
- 8 Teres minor muscle
- 9 Teres major muscle
- 10 Latissimus dorsi muscle
- 11 Thoracolumbar fascia
- 12 Serratus posterior inferior muscle
- 13 Longissimus thoracis muscle
- 14 Rhomboideus major muscle
- 15 Serratus posterior superior muscle
- 16 Trapezius muscle, ascending part
- 17 Serratus anterior muscle
- 18 Pectoralis minor muscle
- 19 Subclavius muscle
- 20 External intercostal muscles
- 21 Internal intercostal muscles
- 22 Abdominal part of pectoralis major muscle
- 23 Sternocostal part of pectoralis major muscle
- 24 Clavicular part of pectoralis major muscle
- 25 Sternocleidomastoideus muscle, origin
- 26 Sternohyoideus muscle, origin
- 27 Sternothyroideus muscle, origin
- 28 Scalenus anterior muscle, insertion
- 29 Transversus thoracis muscle
- Diaphragm**
- 30 Sternal part of diaphragm
- 31 Costal part of diaphragm
- 32 Esophageal hiatus (opening)
- 33 Tendinous centre (phrenic centre)
- 34 Foramen of vena cava
- 35 Aortic hiatus (aortic opening)
- 36 Thoracic part of Esophagus (gullet)
- Heart**
- 37 Right atrium
- 38 Right auricle
- 39 Right ventricle
- 40 Left atrium
- 41 Left auricle
- 42 Left ventricle
- 43 Apex of heart
- 44 Interventricular septum
- 45 Tricuspid valve (right av-valve)
- 46 Pulmonary valve
- 47 Mitral valve (left av-valve)
- 48 Aortic valve
- 49 Papillary muscles
- 50 Right coronary artery of heart
- 51 Posterior interventricular branch of right coronary artery
- 52 Left coronary artery of heart
- 53 Anterior interventricular branch of left coronary artery
- 54 Circumflex branch of left coronary artery
- 55 Coronary sinus
- 56 Left coronary vein
- 57 Posterior interventricular vein
- 58 Small cardiac vein
- 59 Pulmonary trunk
- 60 Right pulmonary artery
- 61 Left pulmonary artery
- 62 Ascending aorta
- 63 Aortic arch
- 64 Brachiocephalic trunk
- 65 Common carotid artery, origin
- 66 Left subclavian artery, 1st portion
- 67 Thoracic part of aorta
- 68 Intercostal artery
- 69 Intercostal nerve
- 70 Posterior intercostal vein
- 71 Azygos vein
- 72 Right brachiocephalic vein
- 73 Left brachiocephalic vein
- 74 Superior vena cava
- 75 Inferior vena cava
- 76 Right pulmonary veins
- 77 Left pulmonary veins
- 78 Thymus gland**
- 79 Thymic branches
- Lung**
- 80 Apex of lung
- 81 Right superior pulmonary lobe
- 82 Horizontal fissure
- 83 Right middle pulmonary lobe
- 84 Oblique fissure
- 85 Right inferior pulmonary lobe
- 86 Diaphragmatic surface of lung
- 87 Pulmonary ligament
- 88 Hilum of lung
- 89 Cardiac impression of lung
- 90 Cardiac incisure of left lung
- 91 Left superior pulmonary lobe
- 92 Lingula of left lung
- 93 Left inferior pulmonary lobe
- 94 Parietal pleura
- 95 Trachea (windpipe)
- 96 Bifurcation of trachea
- 97 Right principal bronchus
- 98 Left principal bronchus
- 99 Bronchus of left superior lobe
- 100 Bronchus of left inferior lobe
- 101 Right superior lobar bronchus
- 102 Right medius lobar bronchus
- 103 Right inferior lobar bronchus
- 104 Glandular lobules of breast**
- 105 Mammary papilla

Abdomen

106 Umbilicus

Muscles

107 Obliquus internus abdominis muscle

108 Obliquus externus abdominis muscle

109 Anterior sheath of rectus abdominus muscle

110 White line of abdomen

111 Rectus abdominis muscle

112 Tendinous intersection

113 Posterior sheath of rectus abdominus muscle

114 Arcuate line

115 Transversus abdominis muscle

116 Quadratus lumborum muscle

117 Psoas major muscle

118 Iliacus muscle

119 Levator ani muscle

120 Transversus perinei profundus muscle

121 Piriformis muscle

Vessels

122 Abdominal aorta

123 Celiac trunk

124 Testicular (ovarian) arteries

125 Inferior mesenteric artery

126 Bifurcation of aorta

127 Common iliac artery

128 Internal iliac artery

129 External iliac artery

130 External iliac vein

131 Internal iliac vein

132 Common iliac vein

133 Abdominal part of esophagus**Stomach**

134 Cardiac part of stomach

135 Fundus of stomach

136 Body of stomach

137 Pyloric part of stomach

138 Pylorus

139 Major gastric curvature

140 Minor gastric curvature

141 Cardiac notch of stomach

142 Angular notch of stomach

143 Gastric folds

144 Right gastric artery

145 Left gastric artery

146 Right gastroepiploic artery

147 Left gastroepiploic artery

148 Greater omentum

Liver

149 Right lobe of liver

150 Left lobe of liver

151 Caudate lobe of liver

152 Quadrate lobe of liver

153 Colic impression of liver

154 Duodenal impression of liver

155 Renal impression of liver

156 Gastric impression of liver

157 Round ligament of liver

158 Falciform ligament of liver

159 Hepatic veins

160 Portal vein of liver

161 Proper hepatic artery

162 Common hepatic duct

163 Cystic duct

164 Gallbladder

165 Common bile duct

Pancreas

166 Pancreatic cauda (pancreatic tail)

167 Pancreatic body

168 Pancreatic head

169 Pancreatic duct

170 SANTORINI's duct

Duodenum

171 Duodenal cap (duodenal bulb)

172 Descending part of duodenum

173 Horizontal part of duodenum

174 Ascending part of duodenum

175 Duodenojejunal flexure

176 Superior duodenal flexure

177 Circular folds of duodenum

178 Lesser duodenal papilla (minor caruncle)

179 Major duodenal papilla (major caruncle of VATER)

180 Gastroduodenal artery

181 Superior mesenteric artery

182 Inferior pancreaticoduodenal artery

183 Jejunal and ileal arteries

184 Superior mesenteric vein

185 Right colic vein

Spleen

186 Hilum of spleen

187 Splenic artery (lienal artery)

188 Splenic vein

189 Jejunum**190 Ileum**

191 Ileocecal valve

Colon

192 Cecum (blind sac)

193 Vermiform appendage

194 Ascending colon

195 Transverse colon

196 Descending colon

197 Sigmoid colon (pelvic colon)

198 Free taenia

199 Mesentery

200 Ileocolic artery

201 Right colic artery

Muscle Figure

English

202 Left colic artery

203 Sigmoid arteries

Kidney

204 Right kidney

205 Renal cortex

206 Pyramids of renal medulla

207 Renal papilla

208 Major renal calix

209 Renal pelvis

210 Right ureter

211 Right renal vein

212 Left renal artery

Suprarenal gland (adrenal gland)

213 Right suprarenal gland

214 Inferior suprarenal artery

215 Suprarenal vein

Pelvic bones

216 Promontory

217 Coccygeal bone

218 Frame of ischial bone

219 Descending ramus of pubis
(inferior pubic ramus)

220 Pubic tubercle

221 Body of pubis

222 Acetabular notch

223 Acetabular fossa

224 Lunate surface

225 Body of ilium

226 Anterior superior iliac spine

227 Wing of ilium

228 Crest of ilium

229 Posterior superior iliac spine

230 Greater ischial notch

Male genital organs

231 Penis

232 Prepuce of penis

233 Glans of penis

234 Cavernous body of penis

235 Spongy body of penis

236 Deep fascia of penis

237 Scrotum

238 Testis

239 Head of epididymis

240 Body of epididymis

241 Cauda of epididymis

242 Spermatic plexus

243 Spermatic cord (testicular cord)

244 Cremaster muscle

245 External spermatic fascia

246 Inguinal (abdominal) canal

247 Superficial inguinal ring, lateral crus

248 Superficial inguinal ring, medial crus

249 Pyramidalis muscle

250 Abdominal peritoneum

251 Deferent duct (spermatic duct)

252 Bladder

253 Prostate

254 Left ureter

255 Seminal vesicle

256 Rectum

257 Sphincter ani externus muscle

258 Sphincter ani internus muscle

259 Transverse rectal fold

260 Masculine urethra, prostatic part

261 Urethra

262 Pubic symphysis

Female genital organs

263 Left ovarian artery

264 Ovarian ligament

265 Ovarian canal (uterine tube)

266 Round ligament of uterus

267 Ovary

268 Broad ligament of uterus

269 Uterus

270 Cervix uteri

271 Ostium of uterine tube

272 Vagina

273 Greater pudendal lip

274 Lesser pudendal lip

275 Clitoris

276 Medial umbilical ligament