



...going one step further



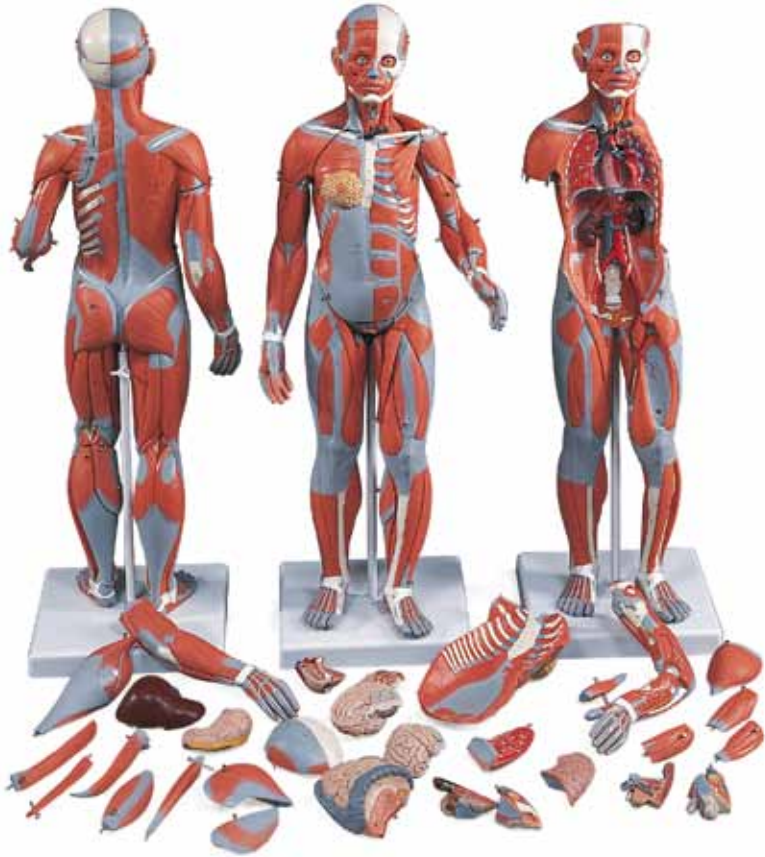

B55

B56

Latin

Caput

Encephalon

Nn. craniales

- 1 Tractus Olfactorius (I)
- 2 Tractus opticus (II)
- 3 N. oculomotorius (III)
- 4 N. trochlearis (IV)
- 5 N. trigeminus (V)
- 6 N. abducens (VI)
- 7 N. facialis (VII), N. vestibulocochlearis (VIII), N. glossopharyngeus (IX), N. vagus (X)

8 Telencephalon, Cerebrum

- 9 Lobus frontalis
- 10 Lobus parietalis
- 11 Lobus occipitalis
- 12 Lobus temporalis
- 13 Sulcus centralis
- 14 Sulcus lateralis (Sylvii)
- 15 Corpus callosum
- 16 Corpus callosum, rostrum
- 17 Corpus callosum, genu
- 18 Corpus callosum, truncus
- 19 Corpus callosum, splenium
- 20 Septum pellucidum

21 Diencephalon

- 22 Fornix
- 23 Plexus choroideus ventriculi tertii
- 24 Thalamus
- 25 Adhaesio interthalamica
- 26 Hypothalamus
- 27 Chiasma opticum
- 28 Recessus infundibuli
- 29 Corpus mamillare

30 Cerebellum

- 31 Arbor vitae
- 32 Flocculus

33 Mesencephalon

- 34 Lamina quadrigemina (Lamina tecti)
- 35 Aquaeductus mesencephali
- 36 Cerebrum, pedunculus

37 Pons

- 38 Ventriculus quartus

39 Medulla oblongata

- 40 Canalis centralis

Cranium internum

- 1 Foveolae granulares
- 2 Sulci arteriae meningae mediae
- 3 Dura mater cranialis
- 4 Sinus sagittalis superior
- 5 Diploe
- Basis cranii**
- 6 Fossa cranii anterior

- 7 Os ethmoidale, lamina cribrosa
- 8 Crista galli
- 9 Canalis opticus
- 10 Hypophysis (Glandula pituitaria)
- 11 Os sphenoidale
- 12 Fissura orbitalis superior
- 13 Foramen rotundum
- 14 Foramen ovale
- 15 Foramen lacerum
- 16 Fossa cranii media
- 17 Eminentia arcuata
- 18 Porus acusticus internus
- 19 Sulcus sinus sigmoidei
- 20 Foramen jugulare
- 21 Clivus
- 22 Fossa cranii posterior
- 23 Os occipitale, protuberantia interna
- 24 Sinus cavernosus
- 25 Plexus basilaris
- 26 Sinus petrosus superior
- 27 Sinus petrosus inferior
- 28 Sinus sigmoideus
- 29 Sinus occipitalis
- 30 Sinus transversus

Cranium externum

- 31 Galea aponeurotica
- 32 Os frontale
- 33 Sutura coronalis
- 34 Os parietale
- 35 Sutura sagittalis
- 36 Sutura lambdoidea
- 37 Os occipitale
- 38 Processus mastoideus
- 39 Porus acusticus externus
- 40 Arcus zygomaticus
- 41 Os zygomaticum
- 42 Maxilla
- 43 Os nasale
- 44 Cartilago alaris major
- 45 Mandibula, ramus
- 46 Mandibula, processus coronoideus
- 47 Mandibula, processus condylaris
- 48 Incisura mandibulae
- 49 Mandibula, angulus
- 50 Mandibula, corpus
- 51 Os hyoideum
- Musculi**
- 52 M. epicranius, M. occipitofrontalis, venter frontalis
- 53 M. temporalis
- 54 M. epicranius, M. temporoparietalis
- 55 M. auricularis superior

- 56 M. epicranius, M. occipitofrontalis, venter occipitalis
 57 M. orbicularis oculi, pars palpebralis
 58 M. orbicularis oculi, pars orbitalis
 59 M. zygomaticus minor
 60 M. levator labii superioris
 61 M. nasalis
 62 M. orbicularis oris
 63 M. zygomaticus major
 64 M. buccinator
 65 M. masseter
 66 M. risorius
 67 M. depressor anguli oris
 68 M. depressor labii inferioris
 69 M. mentalis
 70 M. hyoglossus
 71 M. geniohyoideus
 72 M. mylohyoideus
 73 M. digastricus, venter anterior
 74 M. stylohyoideus
 75 M. omohyoideus, venter superior
 76 M. omohyoideus, venter inferior
 77 M. sternohyoideus
 78 M. sternothyroideus
 79 M. thyrohyoideus
 80 M. cricothyroideus
 81 M. sternocleidomastoideus
 82 M. scalenus anterior
 83 M. scalenus medius
 84 M. scalenus posterior
 85 M. levator scapulae
 86 M. splenius capitis
- Vasa**
- 87 A. carotis communis
 88 A. subclavia
 89 V. jugularis interna
 90 V. jugularis externa
 91 V. subclavia
- Glandulae**
- 92 Glandula lacrimalis
 93 Glandula parotidea
 94 Glandula submandibularis
 95 Glandula thyroidea
 96 Cartilago thyroidea
 97 Lig. thyrohyoideum medianum
 98 Membrana thyrohyoidea
- Extremitas Superior**
- 1 Clavicula
 2 Acromion
 3 Scapula, spina
 4 Humerus
- Musculi**
- 5 M. deltoideus
 6 M. supraspinatus
 7 M. subscapularis
 8 M. coracobrachialis
 9 M. subclavius
 10 M. infraspinatus
 11 M. teres minor
 12 M. teres major
 13 M. latissimus dorsi
 14 M. biceps brachii, caput longum
 15 M. biceps brachii, caput breve
 16 M. brachialis
 17 M. triceps brachii, caput laterale
 18 M. triceps brachii, caput longum
 19 M. triceps brachii, caput mediale
 20 M. brachioradialis
 21 M. extensor carpi radialis longus
 22 M. extensor carpi radialis brevis
 23 M. pronator teres
 24 M. flexor carpi radialis
 25 M. palmaris longus
 26 M. flexor carpi ulnaris
 27 M. flexor digitorum superficialis manus
 28 M. flexor digitorum profundus manus
 29 M. flexor pollicis longus
 30 M. pronator quadratus
 31 M. extensor digitorum manus
 32 M. extensor digiti minimi
 33 M. extensor carpi ulnaris
 34 M. anconeus
 35 M. supinator
 36 M. abductor pollicis longus
 37 M. extensor pollicis brevis
 38 M. extensor pollicis longus
 39 Retinaculum extensorum
 40 Mm. interossei dorsales manus
 41 M. abductor pollicis brevis
 42 M. flexor pollicis brevis
 43 M. adductor pollicis
 44 M. abductor digiti minimi manus
 45 Retinaculum flexorum
 46 M. flexor digitorum superficialis, tendo
 47 M. flexor pollicis longus, tendo
 48 M. extensor pollicis longus, tendo
 49 Connexus intertendinei
 50 M. extensor digitorum manus, tendo
- Vasa**
- 51 A. axillaris
 52 A. brachialis
 53 A. collateralis ulnaris superior
 54 A. radialis
 55 A. ulnaris
 56 A. interossea posterior

Latin

- 57 A. interossea anterior
- 58 Arcus palmaris superficialis
- 59 Aa. digitales palmares communes
- 60 Aa. digitales palmares propriae
- Nervi**
- 61 Plexus brachialis, fasciculus medialis
- 62 Plexus brachialis, fasciculus lateralis
- 63 N. cutaneus brachii medialis
- 64 N. ulnaris
- 65 N. medianus
- 66 N. musculocutaneus
- 67 N. axillaris
- 68 N. radialis
- 69 N. interosseus anterior
- 70 N. radialis, ramus superficialis
- 71 N. cutaneus brachii post. n. radialis

Extremitas Inferior

- 1 Trochanter major
- 2 Patella
- 3 Tibia
- 4 Fibula
- 5 Malleolus medialis
- 6 Malleolus lateralis
- 7 Os metatarsale I
- 8 Calcaneus
- 9 Tendo calcaneus
- Musculi**
- 10 M. gluteus maximus
- 11 M. gluteus medius
- 12 M. piriformis
- 13 M. gemellus superior
- 14 M. obturatorius internus
- 15 M. gemellus inferior
- 16 M. quadratus femoris
- 17 M. tensor fasciae latae
- 18 Tractus iliotibialis
- 19 M. rectus femoris
- 20 M. vastus lateralis
- 21 M. vastus intermedius
- 22 M. vastus medialis
- 23 M. sartorius
- 24 M. iliopsoas
- 25 M. adductor longus
- 26 M. pectineus
- 27 M. gracilis
- 28 M. adductor magnus
- 29 M. semimembranosus
- 30 M. semitendinosus
- 31 M. biceps femoris, caput longum
- 32 M. biceps femoris, caput breve
- 33 M. tibialis anterior
- 34 M. extensor digitorum longus pedis

- 35 M. fibularis (peroneus) longus
- 36 M. fibularis (peroneus) brevis
- 37 M. gastrocnemius, caput laterale
- 38 M. gastrocnemius, caput mediale
- 39 M. soleus
- 40 M. tibialis posterior
- 41 M. popliteus
- 42 M. flexor digitorum longus pedis
- 43 M. flexor hallucis longus
- 44 M. extensor hallucis longus
- 45 M. extensor hallucis brevis
- 46 M. extensor digitorum brevis pedis
- 47 M. abductor digiti minimi pedis
- 48 M. abductor hallucis
- 49 Retinaculum musculorum extensorum inferius

Vasa

- 50 A. femoralis
- 51 V. femoralis
- 52 A. circumflexa femoris lateralis, ramus descendens
- 53 A. circumflexa femoris lateralis, ramus ascendens
- 54 A. poplitea
- 55 A. tibialis posterior
- 56 A. tibialis anterior
- 57 A. malleolaris anterior lateralis

Nervi

- 58 N. ischiadicus
- 59 N. femoralis
- 60 N. tibialis
- 61 N. fibularis communis
- 62 N. fibularis profundus
- 63 N. fibularis superficialis

Truncus

Thorax

- 1 Clavicula
- 2 Sternum
- 3 Sternum, processus xiphoideus
- 4 Sternum, manubrium
- 5 Incisura jugularis
- 6 Lig. sternoclaviculare anterius
- 7 Costa 1-12
- 8 Cartilago costalis
- Musculi**
- 9 M. subclavicus
- 10 M. infraspinatus
- 11 M. teres minor
- 12 M. teres major
- 13 M. latissimus dorsi
- 14 Fascia thoracolumbalis
- 15 M. iliocostalis
- 16 M. serratus posterior inferior

- 17 M. longissimus thoracis
 18 M. rhomboideus major
 19 M. serratus posterior superior
 20 M. rhomboideus minor
 21 M. trapezius, pars descendens
 22 M. trapezius, pars transversa
 23 M. trapezius, pars ascendens
 24 M. serratus anterior
 25 Mm. intercostales externi
 26 Mm. intercostales interni
 27 M. pectoralis minor
 28 M. pectoralis major, pars clavicularis
 29 M. pectoralis major, pars sternocostalis
 30 M. pectoralis major, pars abdominalis
 31 M. transversus thoracis
32 Diaphragma
 33 Hiatus oesophageus
 34 Diaphragma, centrum tendineum
 35 Foramen v. cavae
 36 Hiatus aorticus
37 Oesophagus, Pars thoracica
Cor
 38 Atrium dextrum
 39 Auricula dextra
 40 Ventriculus dexter
 41 Atrium sinistrum
 42 Auricula sinistra
 43 Ventriculus sinister
 44 Septum interventriculare
 45 Valva atrioventricularis dextra
 (Valva tricuspidalis)
 46 Valva trunci pulmonalis
 47 Valva atrioventricularis sinistra (Valva mitralis)
 48 Valva aortae
 49 Truncus pulmonalis
 50 A. pulmonalis dextra
 51 A. pulmonalis sinistra
 52 Aorta, pars ascendens
 53 Aorta, pars thoracica
 54 V. brachiocephalica dextra
 55 V. brachiocephalica sinistra
 56 V. cava superior
 57 V. cava inferior
 58 Vv. pulmonales dextrae
 59 Vv. pulmonales sinistrae
Pulmo
 60 Pulmo dexter, lobus superior
 61 Fissura horizontalis
 62 Pulmo dexter, lobus medius
 63 Fissura obliqua
 64 Pulmo dexter, lobus inferior
 65 Lig. pulmonale
 66 Pulmo, hilum

- 67 Pulmo sinister, lobus superior
 68 Lingula pulmonis sinisteri
 69 Pulmo sinister, lobus inferior
 70 Trachea, bifurcatio
 71 Bronchus principalis dexter
 72 Bronchus principalis sinister
 73 Mamma, lobuli glandulae
 74 Papilla mammaria

Abdomen

- 75 Umbilicus
Musculi
 76 M. obliquus internus abdominis
 77 M. obliquus externus abdominis
 78 Vagina m. recti abdominis, lamina anterior
 79 Linea alba
 80 M. rectus abdominis
 81 Intersectio tendinea
 82 Vagina m. recti abdominis, lamina posterior
 83 Linea arcuata
 84 M. transversus abdominis
 85 M. quadratus lumborum
 86 M. psoas major
 87 M. iliacus
 88 M. piriformis
 89 M. levator ani

Vasa

- 90 Aorta, pars abdominalis
 91 Truncus coeliacus
 92 A. et V. testicularis (ovarica)
 93 A. mesenterica inferior
 94 Aorta, bifurcatio
 95 A. iliaca communis
 96 A. iliaca interna
 97 A. iliaca externa
 98 V. iliaca externa
 99 V. iliaca interna
 100 V. iliaca communis

Gaster

- 101 Cardia
 102 Gaster, fundus
 103 Gaster, corpus
 104 Pars pylorica
 105 Pylorus
 106 A. gastrica dextra
 107 A. gastrica sinistra
 108 A. gastroenteralis dextra
 109 A. gastroenteralis sinistra

Hepar

- 110 Hepar, lobus dexter
 111 Hepar, lobus sinister
 112 Hepar, lobus caudatus
 113 Hepar, lobus quadratus

Latin

- 114 Lig. teres hepatis
115 Lig. falciforme hepatis
116 V. portae hepatis
117 A. hepatica propria
118 Ductus hepaticus communis
119 Ductus cysticus
120 Vesica biliaris
121 Ductus choledochus
Pancreas
122 A. hepatica communis
123 Pancreas, cauda
124 Pancreas, corpus
125 Pancreas, caput
Duodenum
126 Duodenum, ampulla
127 Duodenum, pars descendens
128 Duodenum, pars horizontalis (pars inferior)
129 Duodenum, pars ascendens
130 A. mesenterica superior
131 V. mesenterica superior
132 V. mesenterica inferior
133 Splen (Lien)
134 A. splenica (A. lienalis)
135 V. splenica (V. lienalis)
136 Jejunum
137 Ileum
138 Valva ileocecalis (Valva ilealis)
Colon
139 Cecum
140 Appendix vermiformis
141 Colon ascendens
142 Colon transversum
143 Colon descendens
144 Colon sigmoideum
145 Taenia libera
146 Mesenterium
Ren
147 Ren dexter
148 Ureter dexter
149 V. renalis dextra
150 A. renalis sinistra
Glandula suprarenalis
151 Glandula suprarenalis dextra
152 V. suprarenalis

Ossa Pelvis
153 Os sacrum
154 Os coccygis
155 Os pubis
156 Crista iliaca

Organa genitalia masculina
157 Penis
158 Penis, preputium
159 Penis, glans
160 Penis, corpus cavernosum
161 Penis, corpus spongiosum
162 Scrotum
163 Testis
164 Epididymis, caput
165 M. cremaster
166 Fascia spermatica externa
167 Canalis inguinalis
168 Ductus deferens
169 Vesica urinaria
170 Prostata
171 Ureter sinister
172 Vesicula seminalis
173 Rectum
174 M. sphincter ani externus
175 Urethra
176 Symphysis pubica (discus interpubicus)
177 Peritoneum viscerale

Organa genitalia feminina
178 Tuba uterina (Salpinx)
179 Uterus, lig. teres
180 Ovarium
181 Uterus, lig. latum
182 Uterus
183 Vagina
184 Labium majus pudendi
185 Clitoris

Muscle Figure

English

Head

Encephalon

Cranial nerves

- 1 Olfactory nerves (I)
- 2 Optic nerves (II)
- 3 Oculomotor nerve (III)
- 4 Trochlear nerve (IV)
- 5 Trigeminal nerve (V)
- 6 Abducent nerve (VI)
- 7 Facial nerve (VII), Vestibulocochlear nerve (VIII), Glossopharyngeal nerve (IX), Vagus nerve (X)

8 Cerebrum

- 9 Frontal lobe
- 10 Parietal lobe
- 11 Occipital lobe
- 12 Temporal lobe
- 13 Central sulcus
- 14 Lateral sulcus
- 15 Corpus callosum
- 16 Rostrum of corpus callosum
- 17 Genu of corpus callosum
- 18 Trunk of corpus callosum
- 19 Splenium of corpus callosum
- 20 Pellucid septum

21 Diencephalon

- 22 Fornix
- 23 Choroid plexus of third ventricle
- 24 Thalamus
- 25 Interthalamic connexus
- 26 Hypothalamus
- 27 Optic chiasm
- 28 Infundibular recess
- 29 Mamillary body

30 Cerebellum

- 31 Arbor vitae
- 32 Floccule

33 Mesencephalon

- 34 Lamina quadrigemina
- 35 Aqueduct of mesencephalon
- 36 Peduncle of cerebrum

37 Pons (bridge of Varolius)

- 38 Fourth ventricle

39 Medulla oblongata

- 40 Central canal

Internal skull

- 1 Granular foveolae
- 2 Grooves for middle meningeal artery
- 3 Dura mater of brain
- 4 Superior sagittal sinus
- 5 Diploë
- Cranial base**
- 6 Anterior cranial fossa

- 7 Cribrous lamina of ethmoid bone
- 8 Cock's comb
- 9 Optic canal (optic foramen)
- 10 Pituitary gland (hypophysis)
- 11 Small wing of sphenoid bone
- 12 Superior orbital fissure
- 13 Round foramen
- 14 Oval foramen
- 15 Foramen lacerum
- 16 Medial cranial fossa
- 17 Arcuate eminence
- 18 Internal acoustic pore
- 19 Sulcus of sigmoid sinus
- 20 Jugular foramen
- 21 Clivus
- 22 Posterior cranial fossa
- 23 Internal occipital protuberance
- 24 Cavernous sinus
- 25 Basilar plexus
- 26 Superior petrosal sinus
- 27 Inferior petrosal sinus
- 28 Sigmoid sinus
- 29 Occipital sinus
- 30 Transverse sinus

External skull

- 31 Galea aponeurotica
- 32 Frontal bone
- 33 Coronal suture
- 34 Parietal bone
- 35 Sagittal suture
- 36 Lambdoid suture
- 37 Occipital bone
- 38 Mastoid process
- 39 External acoustic pore
- 40 Zygomatic arch
- 41 Zygomatic bone (cheekbone)
- 42 Maxillary bone
- 43 Nasal bone
- 44 Major alar cartilage
- 45 Ramus of mandible
- 46 Coronoid process of mandible
- 47 Condyle of mandible
- 48 Mandibular notch
- 49 Mandibular angle (angle of jaw)
- 50 Mandibular body
- 51 Hyoid bone
- Muscles**
- 52 Epicranial muscle, Frontal belly of occipitofrontalis muscle
- 53 Temporalis muscle
- 54 Epicranial muscle, Temporoparietalis muscle
- 55 Auricularis superior muscle

- 56 Epicranial muscle, Occipital belly of occipitofrontal muscle
 57 Palpebral part of orbicularis oculi muscle
 58 Orbital part of orbicularis oculi muscle
 59 Zygomaticus minor muscle
 60 Levator labii superioris muscle
 61 Nasal muscle
 62 Orbicularis oris muscle
 63 Zygomaticus major muscle
 64 Buccinator muscle
 65 Masseter muscle
 66 Risorius muscle
 67 Depressor anguli oris muscle
 68 Depressor labii inferioris muscle
 69 Mental muscle
 70 Hyoglossus muscle
 71 Genohyoideus muscle
 72 Mylohyoideus muscle
 73 Anterior belly of digastric muscle
 74 Stylohyoideus muscle
 75 Superior belly of omohyoid muscle
 76 Inferior belly of omohyoid muscle
 77 Sternohyoideus muscle
 78 Sternothyroideus muscle
 79 Thyrohyoideus muscle
 80 Cricothyroid muscle
 81 Sternocleidomastoideus muscle
 82 Scalenus anterior muscle
 83 Scalenus medius muscle
 84 Scalenus posterior muscle
 85 Levator scapulae muscle
 86 Splenius capitis muscle

Vessels

- 87 Common carotid artery
 88 Subclavian artery
 89 Internal jugular vein
 90 External jugular vein
 91 Subclavian vein

Glands

- 92 Lacrimal gland
 93 Parotid gland
 94 Submandibular gland
 95 Thyroid gland
 96 Thyroid cartilage
 97 Medial thyrohyoid ligament
 98 Thyroid membrane

Superior extremity

- 1 Clavicle
 2 Acromion (acromial bone)
 3 Scapular spine
 4 Humerus

Muscles

- 5 Deltoideus muscle
 6 Supraspinatus muscle
 7 Subscapularis muscle
 8 Coracobrachialis muscle
 9 Subclavius muscle
 10 Infraspinatus muscle
 11 Teres minor muscle
 12 Teres major muscle
 13 Latissimus dorsi muscle
 14 Long head of biceps brachii muscle
 15 Short (medial) head of biceps brachii muscle
 16 Brachialis muscle
 17 Lateral head of triceps brachii muscle
 18 Long head of triceps brachii muscle
 19 Medial head of triceps brachii muscle
 20 Brachioradialis muscle
 21 Extensor carpi radialis longus muscle
 22 Extensor carpi radialis brevis muscle
 23 Pronator teres muscle
 24 Flexor carpi radialis muscle
 25 Palmaris longus muscle
 26 Flexor carpi ulnaris muscle
 27 Flexor digitorum superficialis muscle
 28 Flexor digitorum profundus muscle
 29 Flexor pollicis longus muscle
 30 Pronator quadratus muscle
 31 Extensor digitorum muscle of hand
 32 Extensor digiti minimi muscle
 33 Extensor carpi ulnaris muscle
 34 Anconeus muscle
 35 Supinator muscle
 36 Abductor pollicis longus muscle
 37 Extensor pollicis brevis muscle
 38 Extensor pollicis longus muscle
 39 Extensor retinaculum
 40 Dorsal interosseous muscles of hand
 41 Abductor pollicis brevis muscle
 42 Flexor pollicis brevis muscle
 43 Adductor pollicis muscle
 44 Abductor digiti minimi muscle of hand
 45 Flexor retinaculum
 46 Tendon of flexor digitorum superficialis muscle
 47 Tendon of flexor pollicis longus muscle
 48 Tendon of extensor pollicis longus muscle
 49 Tendinous junction
 50 Tendon of extensor digitorum muscle of hand

Vessels

- 51 Axillary artery
 52 Brachial artery
 53 Superior collateral ulnar artery
 54 Radial artery
 55 Ulnar artery

Muscle Figure

English

- 56 Posterior interosseous artery
- 57 Anterior interosseous artery
- 58 Superficial palmar arch
- 59 Common palmar digital arteries
- 60 Proper palmar digital arteries
- Nerves**
- 61 Medial fasciculus of brachial plexus
- 62 Lateral fasciculus of brachial plexus
- 63 Medial cutaneous nerve of arm
- 64 Ulnar nerve
- 65 Median nerve
- 66 Musculocutaneous nerve
- 67 Axillary nerve
- 68 Radial nerve
- 69 Anterior interosseous nerve of forearm
- 70 Superficial branch of radial nerve
- 71 Posterior cutaneous nerve of arm

Inferior extremity

- 1 Greater trochanter
- 2 Patella
- 3 Tibia (shin bone)
- 4 Fibula
- 5 Medial malleolus
- 6 Lateral malleolus
- 7 Metatarsal bone I
- 8 Calcaneus (heel bone)
- 9 Heel tendon

Muscles

- 10 Gluteus maximus muscle
- 11 Gluteus medius muscle
- 12 Piriformis muscle
- 13 Gemellus superior muscle
- 14 Obturator internus muscle
- 15 Gemellus inferior muscle
- 16 Quadratus femoris muscle
- 17 Tensor fasciae latae muscle
- 18 Iliotibial tract
- 19 Rectus femoris muscle
- 20 Vastus lateralis muscle
- 21 Vastus intermedius muscle
- 22 Vastus medialis muscle
- 23 Sartorius muscle
- 24 Iliopsoas muscle
- 25 Adductor longus muscle
- 26 Pectineus muscle
- 27 Gracilis muscle
- 28 Adductor magnus muscle
- 29 Semimembranosus muscle
- 30 Semitendinosus muscle
- 31 Long head of biceps femoris muscle
- 32 Short head of biceps femoris muscle
- 33 Tibialis anterior muscle

- 34 Extensor digitorum longus muscle (of foot)
- 35 Peroneus longus muscle
- 36 Peroneus brevis muscle
- 37 Lateral (great) head of gastrocnemius muscle
- 38 Medial head of gastrocnemius muscle
- 39 Soleus muscle
- 40 Tibialis posterior muscle
- 41 Popliteus muscle
- 42 Flexor digitorum longus muscle
- 43 Flexor hallucis longus muscle
- 44 Extensor hallucis longus muscle
- 45 Extensor hallucis brevis muscle
- 46 Extensor digitorum brevis muscle of foot
- 47 Abductor digiti minimi muscle of foot
- 48 Abductor hallucis muscle
- 49 Cruciate ligament of ankle

Vessels

- 50 Femoral artery
- 51 Femoral vein
- 52 Descending branch of lateral circumflex femoral artery
- 53 Ascending branch of medial circumflex femoral artery
- 54 Popliteal artery
- 55 Posterior tibial artery
- 56 Anterior tibial artery
- 57 Lateral anterior malleolar artery

Nerves

- 58 Sciatic nerve
- 59 Femoral nerve
- 60 Tibial nerve
- 61 Common fibular nerve
- 62 Deep peroneal nerve
- 63 Superficial fibular nerve

Trunk

Thorax

- 1 Clavicle
- 2 Breast bone
- 3 Xiphoid process
- 4 Manubrium of sternum
- 5 Jugular notch
- 6 Anterior sternoclavicular ligament
- 7 Rib 1-12
- 8 Costicartilage (costal cartilage)

Muscles

- 9 Subclavius muscle
- 10 Infrapinatus muscle
- 11 Teres minor muscle
- 12 Teres major muscle
- 13 Latissimus dorsi muscle
- 14 Thoracolumbar fascia
- 15 Iliocostalis muscle

- 16 Serratus posterior inferior muscle
- 17 Longissimus thoracis muscle
- 18 Rhomboideus major muscle
- 19 Serratus posterior superior muscle
- 20 Rhomboideus minor muscle
- 21 Trapezius muscle, descending part
- 22 Trapezius muscle, transverse part
- 23 Trapezius muscle, ascending part

- 24 Serratus anterior muscle
- 25 External intercostal muscles
- 26 Internal intercostal muscles
- 27 Pectoralis minor muscle
- 28 Clavicular part of pectoralis major muscle
- 29 Sternocostal part of pectoralis major muscle
- 30 Abdominal part of pectoralis major muscle
- 31 Transversus thoracis muscle

32 Diaphragm

- 33 Esophageal hiatus (opening)
- 34 Tendinous centre (phrenic centre)
- 35 Foramen of vena cava
- 36 Aortic hiatus (aortic opening)

37 Thoracic part of Esophagus (gullet)**Heart**

- 38 Right atrium
- 39 Right auricle
- 40 Right ventricle
- 41 Left atrium
- 42 Left auricle
- 43 Left ventricle
- 44 Interventricular septum
- 45 Tricuspid valve (right av-valve)
- 46 Pulmonary valve
- 47 Mitral valve (left av-valve)
- 48 Aortic valve
- 49 Pulmonary trunk
- 50 Right pulmonary artery
- 51 Left pulmonary artery
- 52 Ascending aorta
- 53 Thoracic part of aorta
- 54 Right brachiocephalic vein
- 55 Left brachiocephalic vein
- 56 Superior vena cava
- 57 Inferior vena cava
- 58 Right pulmonary veins
- 59 Left pulmonary veins

Lung

- 60 Right superior pulmonary lobe
- 61 Horizontal fissure
- 62 Right middle pulmonary lobe
- 63 Oblique fissure
- 64 Right inferior pulmonary lobe
- 65 Pulmonary ligament
- 66 Hilum of lung

- 67 Left superior pulmonary lobe
- 68 Lingula of left lung
- 69 Left inferior pulmonary lobe
- 70 Bifurcation of trachea
- 71 Right principal bronchus
- 72 Left principal bronchus
- 73 Glandular lobules of breast**
- 74 Mammary papilla

Abdomen

- 75 Umbilicus
- Muscles**
- 76 Obliquus internus abdominis muscle
- 77 Obliquus externus abdominis muscle
- 78 Anterior sheath of rectus abdominus muscle
- 79 White line of abdomen
- 80 Rectus abdominis muscle
- 81 Tendinous intersection
- 82 Posterior sheath of rectus abdominus muscle
- 83 Arcuate line
- 84 Transversus abdominis muscle
- 85 Quadratus lumborum muscle
- 86 Psoas major muscle
- 87 Iliacus muscle
- 88 Piriformis muscle
- 89 Levator ani muscle

Vessels

- 90 Abdominal aorta
- 91 Celiac trunk
- 92 Testicular (ovarian) artery and vein
- 93 Inferior mesenteric artery
- 94 Bifurcation of aorta
- 95 Common iliac artery
- 96 Internal iliac artery
- 97 External iliac artery
- 98 External iliac vein
- 99 Internal iliac vein
- 100 Common iliac vein

Stomach

- 101 Cardiac part of stomach
- 102 Fundus of stomach
- 103 Body of stomach
- 104 Pyloric part of stomach
- 105 Pylorus
- 106 Right gastric artery
- 107 Left gastric artery
- 108 Right gastromental artery
- 109 Left gastromental artery

Liver

- 110 Right lobe of liver
- 111 Left lobe of liver
- 112 Caudate lobe of liver
- 113 Quadrate lobe of liver

Muscle Figure

English

- 114 Round ligament of liver
- 115 Falciform ligament of liver
- 116 Portal vein of liver
- 117 Proper hepatic artery
- 118 Common hepatic duct
- 119 Cystic duct
- 120 Gallbladder
- 121 Common bile duct

Pancreas

- 122 Common hepatic artery
- 123 Pancreatic cauda (pancreatic tail)
- 124 Pancreatic body
- 125 Pancreatic head

Duodenum

- 126 Duodenal cap (duodenal bulb)
- 127 Descending part of duodenum
- 128 Horizontal part of duodenum
- 129 Ascending part of duodenum
- 130 Superior mesenteric artery
- 131 Superior mesenteric vein
- 132 Inferior mesenteric vein

133 Spleen

- 134 Splenic artery (lienal artery)
- 135 Splenic vein

136 Jejunum

137 Ileum

- 138 Ileocecal valve

Colon

- 139 Cecum (blind sac)
- 140 Vermiform appendage
- 141 Ascending colon
- 142 Transverse colon
- 143 Descending colon
- 144 Sigmoid colon (pelvic colon)
- 145 Free taenia
- 146 Mesentery

Kidney

- 147 Right kidney
- 148 Right ureter
- 149 Right renal vein
- 150 Left renal artery

Suprarenal gland (adrenal gland)

- 151 Right suprarenal gland
- 152 Suprarenal vein

Pelvic bones

- 153 Sacral bone
- 154 Coccygeal bone
- 155 Pubic bone
- 156 Crest of ilium

Male genital organs

- 157 Penis

- 158 Prepuce of penis
- 159 Glans of penis
- 160 Cavernous body of penis
- 161 Spongy body of penis
- 162 Scrotum
- 163 Testis
- 164 Head of epididymis
- 165 Cremaster muscle
- 166 External spermatic fascia
- 167 Inguinal (abdominal) canal
- 168 Deferent duct (spermatic duct)
- 169 Bladder
- 170 Prostate
- 171 Left ureter
- 172 Seminal vesicle
- 173 Rectum
- 174 Sphincter ani externus muscle
- 175 Urethra
- 176 Pubic symphysis
- 177 Visceral peritoneum

Female genital organs

- 178 Ovarian canal (uterine tube)
- 179 Round ligament of uterus
- 180 Ovary
- 181 Broad ligament of uterus
- 182 Uterus
- 183 Vagina
- 184 Greater pudendal lip
- 185 Clitoris